

Department of Pediatrics  
Division of Pediatric Oncology  
All India Institute of Medical Sciences, New Delhi

9734461504



शरीरमाद्यं खलु धर्मसाधनम्

Patient Note Book



Sample ID: 2025-BI  
Patient's Blood Group: R Pos  
Patient's Name: SNEHA MANDAL  
Hospital: AIIMS  
Product: PHBC  
Blood Group: R Pos  
Washed No. 4  
Plasma No. 20  
Heparin: ALKIS Heparin  
Patient's Name: SNEHA MANDAL  
Sample ID: 2025-BI  
ISSUE / COMPATIBILITY LABEL

Sample ID: 2025-S04058  
Patient's Blood Group: R Pos  
Patient's Name: SNEHA MANDAL  
Hospital: AIIMS  
Product: PHBC  
Blood Group: R Pos  
Washed No. 4  
Plasma No. 20  
Heparin: ALKIS Heparin  
Patient's Name: SNEHA MANDAL  
Sample ID: 2025-BI  
ISSUE / COMPATIBILITY LABEL

ie: ..... SNEHA MANDAL .....

1: ..... 107789726 .....

Diagnosis: ..... ~~Leukemia~~ SLL (CLL) .....

## Patient Details

Name: *Sneha Mandal*

Age / Gender: *Tapan Mandal 11/11 F*

Father's Name: *11/11 Tapan Mandal*

Address: *Sanganpur, West Bengal*

Contact No: *97344 61504*

POC / PCSC No.: *335/24*

Diagnosis: *BCOR Sarcoma*

Remarks :

- Counselling done
- Accommodation - NGP (Cankids).
  - betadine gargle 21
  - thermometer
  - hitz bath
  - personal hygiene
  - Danger signs explained
  - Blood donation:

### PICC Line Care

अगर आपके बच्चे को PICC Line Care लगी हुई है तो डे केयर के ड  
से जरूर संपर्क करें।

0620 85698

# Diagnostic Work UP & Risk Stratification

Symptomatic since Jan 2023. Pain in L  
 & lumbar region. Edema & Hematuria (1 month)

Underwent Lympho node biopsy & LUN sampling  
 (Outside) on 8/6/24

- On Op Imaging - Proximal intra pelvic mass &  
 Ureteric extension. Kidney hydronephrosis  
 were filling post-surgery. Lymph nodes  
 going with nodes.

Sub Scapular Hematoma (3)

- Histopath - monomorphic cells &  
 areas of infarction, brisk mitosis  
 abundant eosinophilia BCR neg  
 cyclin D1 focal (2). WT1 - neg.  
 NO + Anaplastic Wter SS18 - neg.  
 CKK. CK - neg.

Anaplastic Sarcoma

BIOP 2  
awaited

Name of treatment protocol

NRSTS

19/03/2025

Lt Renal Anaplastic carcinoma

↓  
Refractory disease

• on OMT.

Had. Bed Sores.

↓  
on conservative mfr.

LFT/RFT in  
present issue:

- Intermittent fever/cough
- persistent bed sore.
- Refractory malignancy

last PET CT  
(21/12/24)

Metabolically active  
left renal fossa &  
A-C LN & peritoneal  
deposits & D6 vertebral  
lesion

- Metabolic activity  
in rt atrium.

Adv.  
CBC.

① Ref to OAPM. → IRCH.

② Pediatric surgery follow up for  
bad decubitus ulcer.

③ USG abd  
↓  
for disease status

④ Continued OMT.

⑤ If CBC ok can start next  
OMT

Rev & report 22/3/25

Hritesh Singh.

Red Onco

Dietician

review  
(215)

↓  
All cancers  
for NG

3) Stop vomiting

4) nutrition - Protein R. no 215

5) ADAMS HELPLINE - 98105 90067  
ph no.

6) Cont. Septum

Further wants to take child home  
2) Discussed about review at local hospital  
for supportive care at Thakur Prasad Cancer Hospital

K/V - 2 months - March

19/5/2025

Wednesday

9 am

To,

CFAA

Delaji

Ram

RECEIVED  
CFAA  
20/5/2025

27/5/2025

Kindly help Mr. Sacha Mandak, with a wheel  
chair - c/o Dysplastic Sarcoma & Grade 4 Cancer  
men and Paralysis & wheel chair, as they  
require it to travel to hospital and visit cells



डॉ. रचना सेठ  
Dr. RACHNA SETH  
अध्यापक/Professor  
बालरोग विभाग/Department of Pediatrics  
आर्य समाज/Arjuna New Delhi-29

20/03/25

CGC: 2.9  $\left( \begin{array}{l} 8370 \\ 6020 \end{array} \right) 1.52 \text{ hr}$

100

q/s

Ru -> clear

HR - 130/min

RR - 18/min

NR -> S, L, M, P

. no gagging

. no haemic murmur

Adu

1. shift to casualty. (infectious)

SP+IPP+

CR235

2. urgent PRBC transfusion  
in 2 aliquots @ 500ml each

3. casualty SR informed



22/3/25

Diagnosis: 1. Renal Anaplastic Sarcoma /  
refractory to

2. good pressure sore

(on arm)

(conservative to b)

-> received PRBC Tx on 20/03 in casualty

-> post GT CGC: 6.0  $\left( \begin{array}{l} 8,800 \\ 7,290 \end{array} \right) 1.77 \text{ hr}$

BS4 w/A -> 2 circumscribed masses - 2.5 x 2.5 cm in LIF

(20/3)

2 model

? primary H/S

L.R. -> not visualised (post op)

R.R. -> ... 37

अ. भा. जा. सं. अस्पताल / A.I.I.M.S. HOSPITAL

बहिरंग रोगी विभाग / Out Patient Department

अस्पताल में अन्तर धूम्रपान मना है / SMOKING IS PROHIBITED IN HOSPITAL PREMISES

कमरा / Room  
UHD 107842736

Queue / संख्या  
F90

Unit - I Paediatric Surgery  
OPD

Dept No 20240220006257

बहिरंग रोगी सं. / O.P.D. Regn. No.

OPR-6

HA MONDAL

D TAPAN MONDAL  
12V 5V 1V D. P. (महिला)  
MAHABATPUR BAGARPUR, WEST  
BENGAL Pin 8, INDIA  
Ph 9734481504 General Rs. 0  
Follow Up Patient



लिंग  
Sex

आयु  
Age

पता / Address

निदान / Diagnosis

① Kerat angioplastic sarcoma

दिनांक / Date

उपचार / Treatment

84

refractory disease

referred from Keras for Edisons

Appendix

17/4/25

Adv - logrolling

- daily dressing

fluoroplastic on.

17/4/25

Sing

MANAV SEWANGO

CLEAN AND GREEN AIIMS / एम्स का यही संकल्प, स्वच्छता से काया कल्प

अंगदान - जीवन का बहुमूल्य उपहार / ORGAN DONATION - A GIFT OF LIFE  
O.R.B.O., AIIMS, 26588360, 26593444, www.orbo.org Helpline - 1060 (24 hrs service)

मेरा अस्पताल  
meraaspatal.nhp.gov.in



डा. बी. आर. अम्बेडकर संस्थान रोटरी कैंसर अस्पताल  
Dr. B.R. Ambedkar Institute Rotary Cancer Hospital

I.I.M.S. HOSPITAL

OPR-6

Outpatient Department

PROHIBITED IN HOSPITAL PREMISES

DR. B.R. AMBEDKAR

Dr. B.R. AMBEDKAR

Dr. B.R. AMBEDKAR

Dr. B.R. AMBEDKAR

Dr. B.R. AMBEDKAR



Dr. B.R. AMBEDKAR

Dr. B.R. AMBEDKAR

Dr. B.R. AMBEDKAR

Dr. B.R. AMBEDKAR

आरोग्य पत्रिकेत स/O.P.D. Regn. No.

Sex

Age

जन्म तिथि/Date of Birth

निदान/Diagnosis

Uteral Angioblastic Sarcoma Pt. (E) Phosphorus (8/6/24)

दिनांक/Date

उपचार/Treatment

19/03/25

04 APR 2025

60

Complaints of pain over the  
wound area and  
gradually progressive in nature

Patient has stopped taking morphine 10mg (IR) 1/2 tab 4 times  
2-3 times

Rx - morphine 10mg (IR) 1/2 tab 4 times  
1/2 - 1/2 - 1/2 - 1/2 - 1  
Eam 10am 2pm 6pm 10pm

1. Pain 50mg 1/2 tab TDS  
(1/2 - 1/2 - 1/2)

2. Paracetamol 500mg 1-4-4  
Symp hematin plus 2 tsp (X-X-X-X)

Fin after 15 days (02/04/25) or so

Bed side dressing  
not properly advised.

Next appointment

Date 2/4/25

Room No 60

Time 2:00pm

Appointment ID

(Signature)

अंगदान-जीवन का बहुमूल्य उपहार/ORGAN DONATION - A GIFT OF LIFE

O.R.B.O., AIIMS, 26588360, 26593444, www.orbo.org Helpline - 1060 (24 hrs service)

बाहर से आने वाले रोगियों के लिए धर्मशाला की सुविधा उपलब्ध है/Dharamshala facility is available for outstation patients

23/1/2015

(2) Solid Anaplastic renal Sarcoma  
metastatic to Spine

B/L paraplegic & Bowel/Bladder dysfunction

Admitted

3.10.2014 - 2.1.2015

P.W. G.I. Pain

Septic Shock

Grade 4 decubitis ulcer

- recently, no acute changes

- no fever

- no diarrhoea / abd. pain

- dressing of the wound - performed by father - NS  
twice daily

DIC

- no fever

- vitals -

Fully on Side

✓ on

Clostridialysin

300mg qm

✓ Linezolid

500mg 2/4

- Septic 11/11.  
NS.

NS/CVS - RMS

- Grade 4 ulcer

L/C - Extensive wound (4)

- Granulation tissue (4) no slough

11 - soft, no tenderness

(2) Solid - ill-defined mass



# अ० भा० आ० सं० अस्पताल / A.I.I.M.S. HOSPITAL

## बहिरंग रोगी विभाग / Out Patient Department

अस्पताल के अन्दर धूम्रपान न करना / SMOKING IS PROHIBITED IN HOSPITAL PREMISES



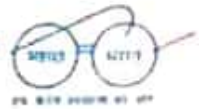

Burns & Plastic Surgery block,  
UHID:107984412

कमरा / Room  
17

OPR-6



Dept No: 20241720011590

Queue /  
संख्या N2  
UNIT-I, Burns & Plastic  
Surgery

ब० र० वि० पंजीकृत सं० / O.P.D. Regn. No.

SNEHA MONDAL

D/O TAPAN MONDAL  
12Y 6M 9D / Faint (रही)  
MAHABATPUR PO SAGARPUR, DIST  
PASCHIM MEDINIPUR WEST BENGAL  
Ph: 973461504 General Rs. C  
New Patient

फर: ०८/१२/२४



Reporting: 08:54:13  
09/12/2024

आयु  
Age

पता / Address

रोग / Diagnosis

दिनांक / Date

उपचार / Treatment

Patient is a case of (L) Grade IV squamous carcinoma  
to metastatic disease to parastylegia  
Referred to Plastic Surgery for debridement & wound  
care to prevent BLE Thrombocytopenia  
Dressing given - (21)

Dr. [Signature]

[Signature]

O/E - , Grade IV facial wound @ to nostril base

L And eye is @ 4cm away from  
distal edge of wound

• Grade II BLE Thrombocytopenia @ to unhealthy  
to nostril base  
• ASD done



अ० भा० आ० सं० अस्पताल / A.I.I.M.S. HOSPITAL  
बहिरंग रोगी विभाग / Out Patient Department



PROHIBITED IN HOSPITAL PREMISES

रोगी विवरण विभाग  
UHID: 107780728  
ASHA: 81 6473 8325 7534  
Dept No: 20040100000000000000  
RIPPA  
SNEHA MONDAL

कमरा / Room  
C-209  
Queue /  
संख्या F11  
Unit: Paediatric

OPR-6

OPD (Open) Patients  
12V 3M 17D 14 10/12/25  
Inpatient on register: WEST BENGAL  
Ph D NOA  
Ph 8734451504 General No. 3  
Follow Up Patients

बार कोड  
Reporting: 18/11/25  
28/12/2024

रोगी/रोगी सं./OPD Regn. No.

आयु  
Age

पता/Address

निदान/Diagnosis

दिनांक/Date

उपचार/Treatment

N/V OM 04/01/25  
9AM

CB  
LFT/RT

Adv

1. refer to Radiation OPD (GRH)  
for consult

2. refer to PMR OPD for  
consult

3. Next OPD 29/3/25  
1 CB/LFT/RT

Adv

\* To daycare

Kindly change play's collar

⇒ send UFR, UFR



CLEAN AND GREEN AIIMS / एम्स का यही सत्य, स्वच्छता से काम चलता है

अंगदान-जीवन का बहुमूल्य उपहार / ORGAN DONATION - A GIFT OF LIFE

O.R.B.O., AIIMS, 26588360, 26593444, www.orbo.org Helpline - 1060 (24 hrs service)



meraaspatal.nhp.gov.in



अ० भा० आ० सं० अस्पताल / A.I.I.M.S. HOSPITAL  
वहिरंग रोगी विभाग / Out Patient Department

अस्पताल के अन्दर धूम्रपान, गला ८१ / SMOKING IS PROHIBITED IN HOSPITAL PREMISES



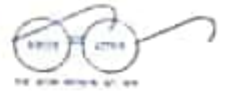

रोगी / Unit  
विभाग Dept.

रोगी का पहचान / Patient ID  
UHD/107842738



Dept No. 20240220000257

SNEHA MONDAL

Dr. TAPAN MONDAL  
124, 101/20, 1st Floor,  
MAHASATPUR SAGARPUR, WEST  
BENGAL, INDIA  
Ph: 9734461504  
New Patient

General Rx. 0

कमरा / Room  
Q-31  
N26  
Unit-I, Paediatric Surgery  
OPD

OPR-6

रिजिस्ट्रेशन / O.P.D. Regn. No.

पता / Address



Reporting: 0977732  
23/10/2024

निदान / Diagnosis

Resected intrapelvic  
mass & evaluation.

दिनांक / Date

उपचार / Treatment

15/10/24  
38 kg  
GFR < 10  
R - 86%  
8527 ml/min

- Lt renal mass & small size
- Crabdo (14/10) Lt test is non of (K) : Lt Ventricle (nt)
- patient has suspected of (D) pyelonephritis
- non functioning kidney
- underwent left nephrectomy - 7/6/2024

HTA - 15/10/24

(D) Kidney - HDN & patchy  
patchy cortical buildup  
P - marked cortical dysfunction  
& obstructive pattern  
minimal lce

- currently presented a mass in  
left suprapubic region - X 1 month
- has been on regular H in foetal  
e/e -
- soft non distended abdomen
- hard, palpable mass in left suprapubic  
region 10x8cms

Copy of (D) kidney - 24/10/24  
(nt) Gross renal cell carcinoma  
tumor interstitial nephritis  
Malignant tumour  
Copy of (D) kidney - 20/10/24  
tumor cells positive for cytokeratin

Advice.

- CT films to be submitted in 100m34
- To be discussed in RC
- Review in OPD @ 9am on 10/10/24
- Take Histo & cytology



CLEAN AND GREEN AIIMS / हमें का पाले स्वस्थ स्वच्छता से बना है  
अंगदान जीवन का बहुमूल्य उपहार / ORGAN DONATION - A GIFT OF LIFE  
O.R.B.O. AIIMS. 26588360, 26593444, www.orbo.org Helpline - 1060 (24 hrs service)



2/12/24

## ① Renal Anaplastic carcinoma / metastatic

complication → paraplegia / grade IV Bedsores /  
Autonomic dysfunction.

on oral OMT

o/o 3 episodes of vomiting ∴ yesterday.  
bilious (+).

NO pain abd / distension

NO constipation / fever / cough

o/c HD stable  
chest clear.

PET (13/12) → ② atrium heterogeneous lesion +  
enlargement

① Renal fossa mass →  $6 \times 3.6 \times 9.1$  cm  
abutting stomach / spleen / pancreas.

③ → FDG avid peritoneal mass (+).  
Aorto caval LN.

D6 → lytic lesion.

Did not compare with previous scan.

W: ? Rb size → 2° to mechanical obstruction  
by mass.

plan

① PET discussion

② PRBC from daycare 29 (23/14/24)

Pd 12  
11370 / 1.59L  
6.1 / 94.1 / 1.5  
Neutrophilia.

26/3

Incha Mondak

12/1/18

Assis: (2) Renal  
Anaplastic  
sarcoma

bowel-bladder  
incontinence

← paraplegia

gd (IV) pressure  
sore

on OM1  
due to

cycle (2)

[on conservative Mx  
daily dressing]

• paraplegia (2)

no in situ

gd IV bed sore

— no active dis  
granulation tissue (2)

• counts

4.3  
2+13  
7860  
5950  
2.14100

~ no slo CHF

h+TIRPT - (2)

10/12/24

Plan in Daycase

PET-CT scan given in May 2025.

Request for expedited given ✓.

OMT protocol given.

Advice:

1. PREDNISOLONE 10mg 2-1 1/2 X 7 days  
PANTOPRAZOLE 20mg QOD X 7 days.
2. ETOPOSIDE 50mg 1 tab QD X 3 weeks.
3. N/V 10/12/24 E CBC

18/12/24

CLD. L1001 anaplastic sarcoma/  
Metastatic disease / paraplegia / Bowel bladder  
dysfunction / grade IV sacral fracture /

Received Prednisolone grade IV BL stochastic fore.  
from 10/12 to 17/12

CBC

FE

27510  
4.7 25610 4.86L

→ no fever

→ no vomiting.

→ no wt

→ ~~no~~



ভারত সরকার  
Government of India



তপন মন্ডল

Tapan Mondal

পিতা : অনিল মন্ডল

Father : Anil Mondal

জন্মতারিখ : DOB : 04/04/1984

পুরুষ / Male



6601 7347 6823

আধার - সাধারণ মানুষের অধিকার



Aadhaar no. issued: 25/01/2017

भारत सरकार

Government of India



Sneha Mondal

Date of Birth/DOB: 11/05/2012

Female/ FEMALE

आधार पहचान का प्रमाण है, नागरिकता या जन्मतिथि का नहीं।  
इसका उपयोग (ऑनलाइन प्रमाणीकरण, या क्यूआर कोड/  
ऑफलाइन एक्सएमएल की स्कैनिंग) के साथ किया जाना चाहिए।

**Aadhaar is proof of identity, not of citizenship  
or date of birth. It should be used with verification (online  
authentication, or scanning of QR code / offline XML).**

**6194 4688 4406**

**मेरा आधार, मेरी पहचान**



भारतीय विशिष्ट पहचान प्राधिकरण

Unique Identification Authority of India



Address:

D/O Khuku Mondal, -, -, Mahabatpur, PO  
Sagarpur, DIST: Paschim Medinipur  
West Bengal - 721211

Details as on: 04/08/2024



MANAV SEWA NGO

**6194 4688 4406**

**VID : 9154 3487 6701 2911**



1947



help@uidai.gov.in



www.uidai.gov.in